Arterie della circolazione polmonare

→ Terminali



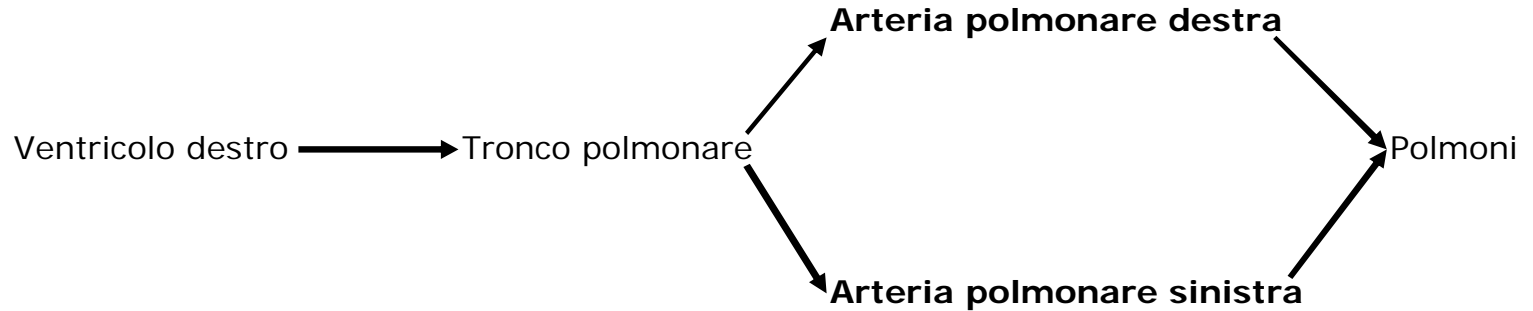

Arterie della circolazione generale



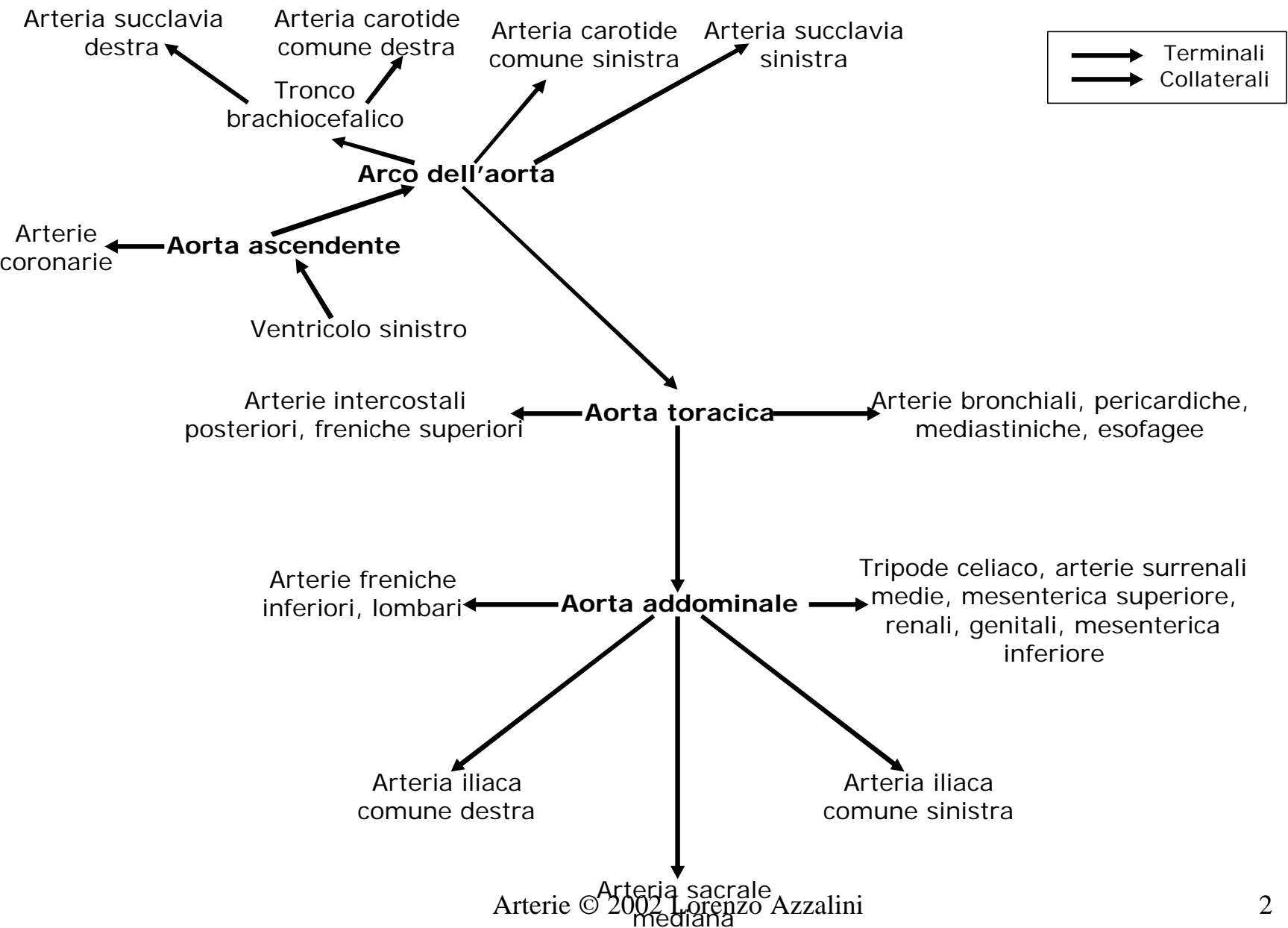

Arteria carotide comune



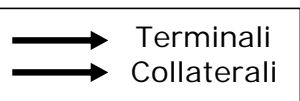

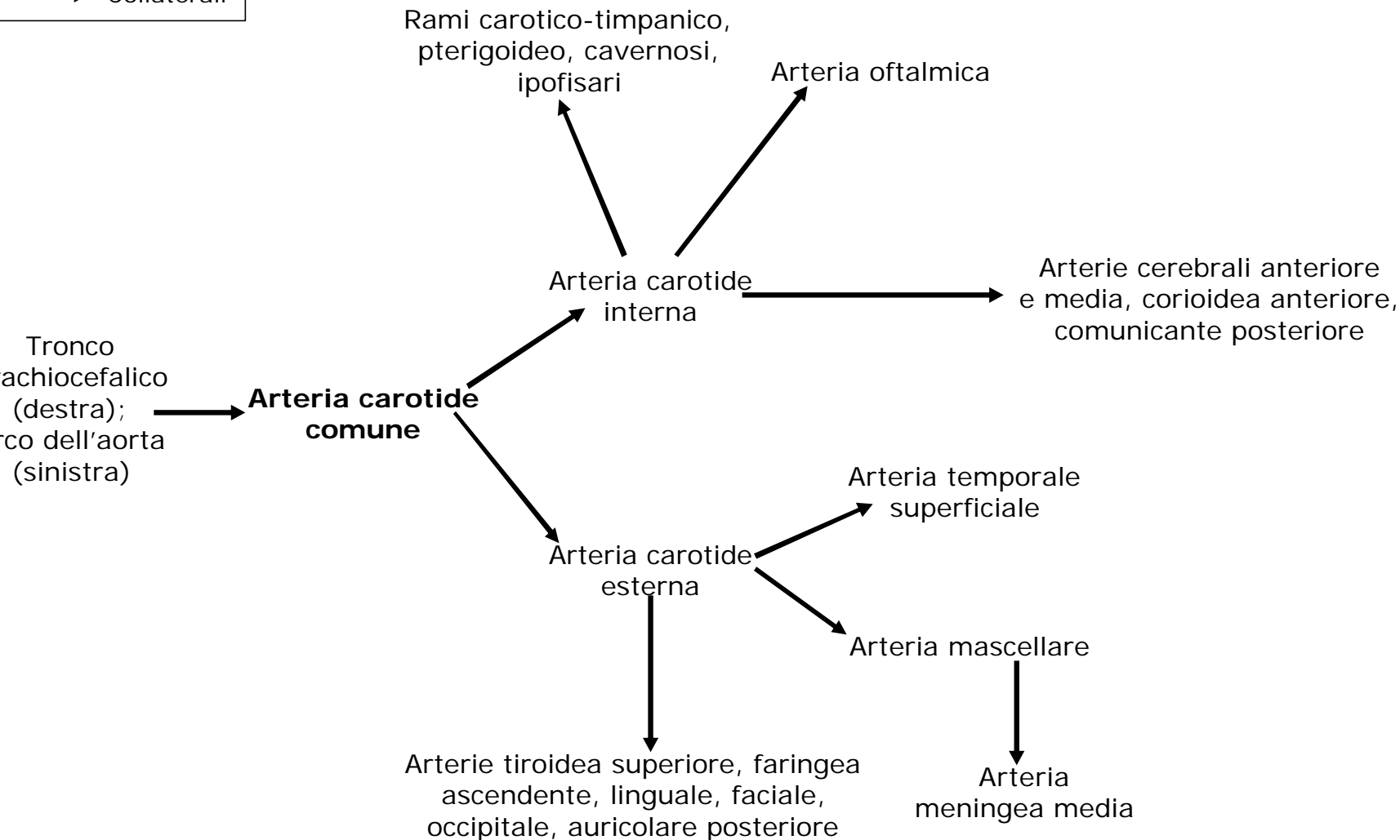

Arteria succlavia



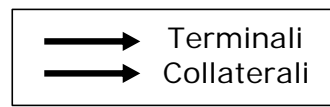

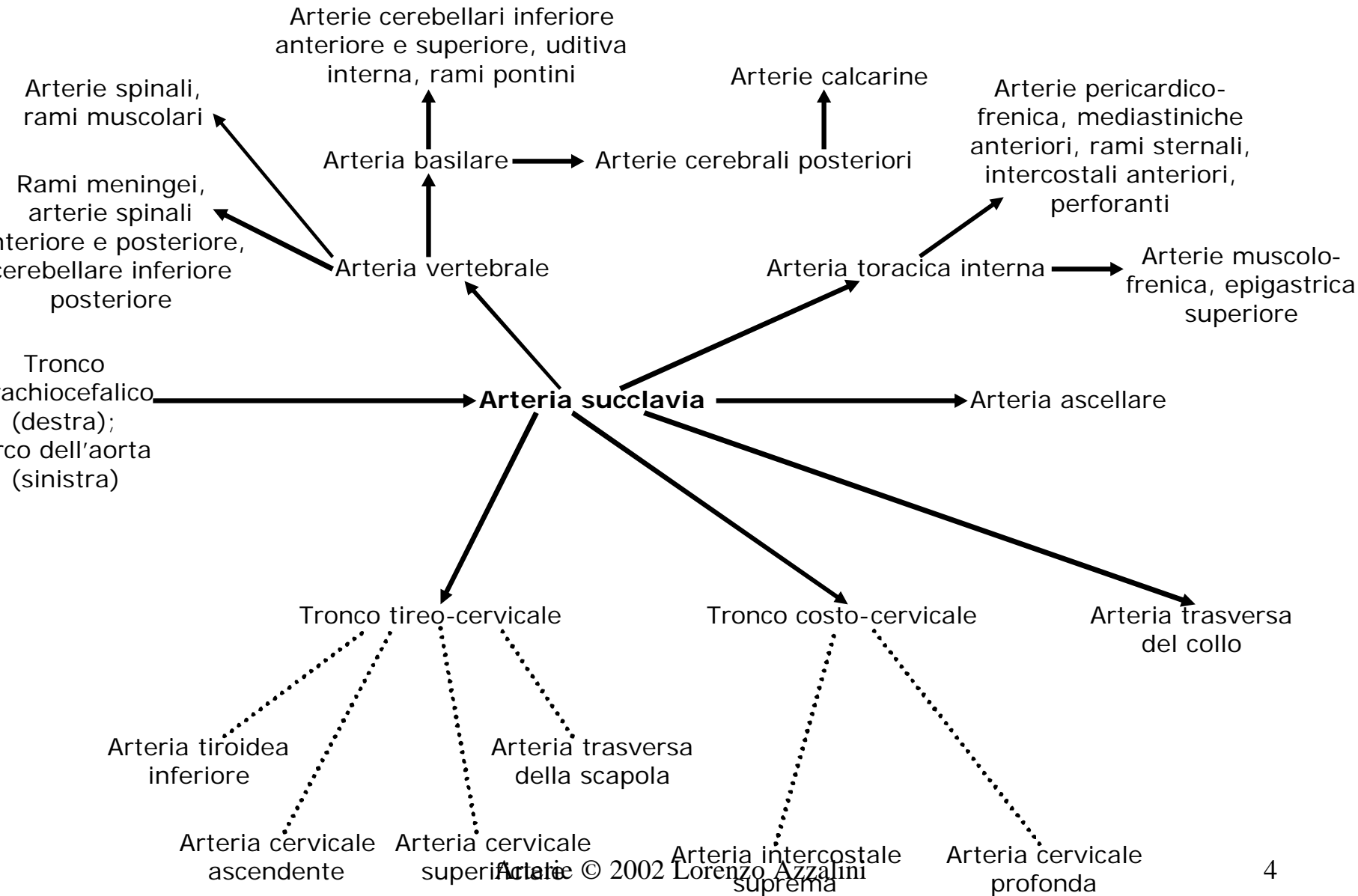

Arteria ascellare



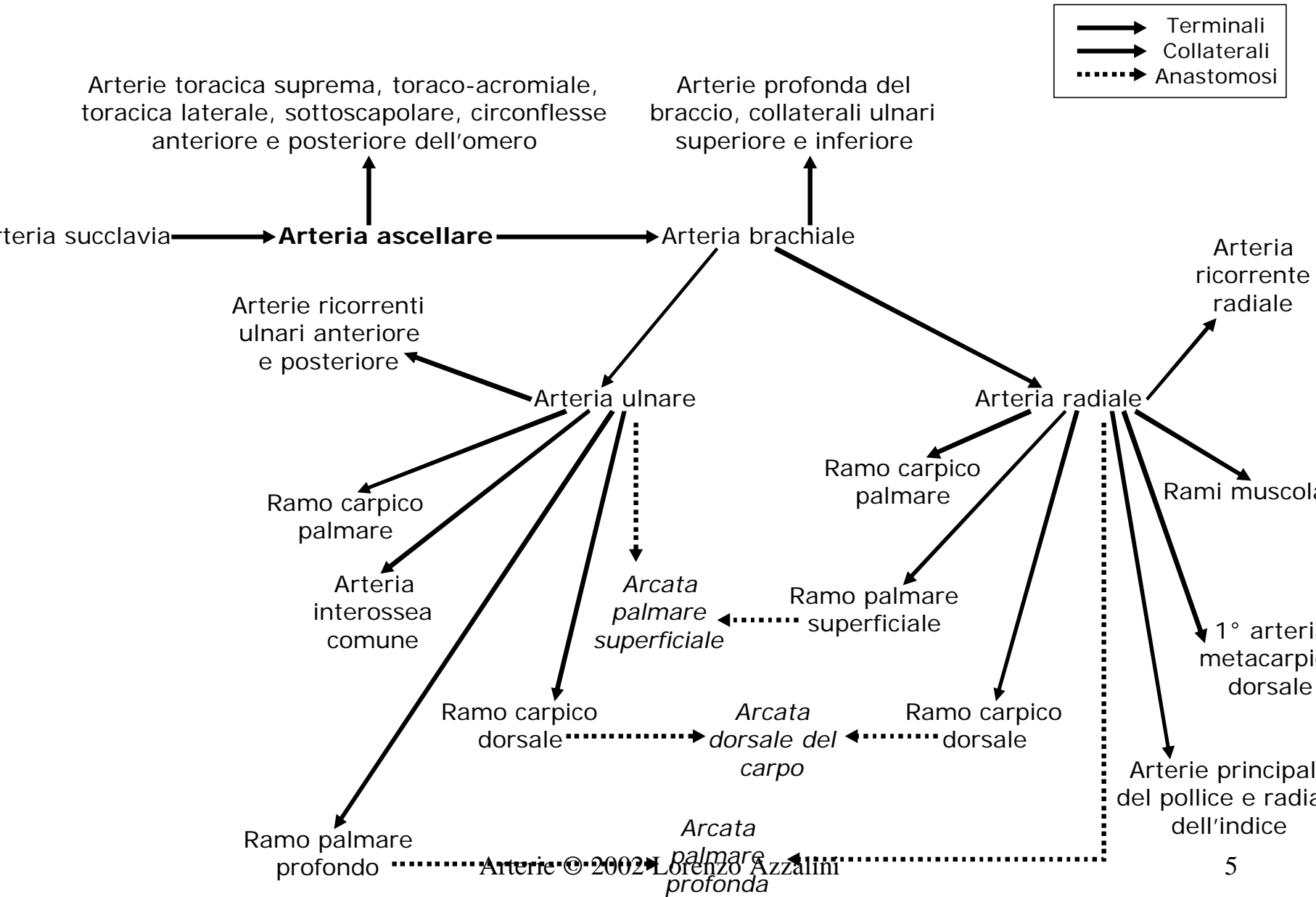

Circolo di Willis

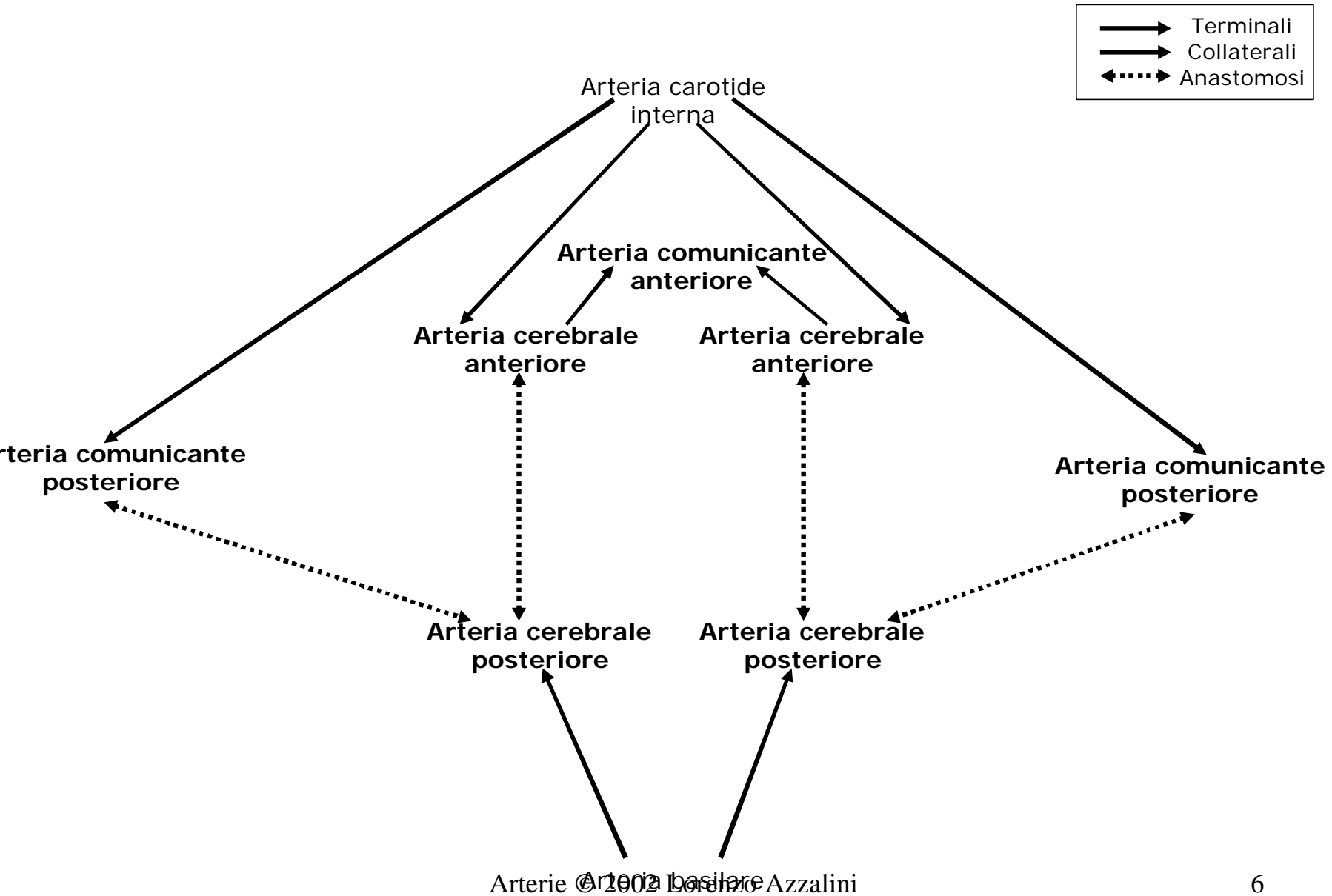

Aorta ascendente

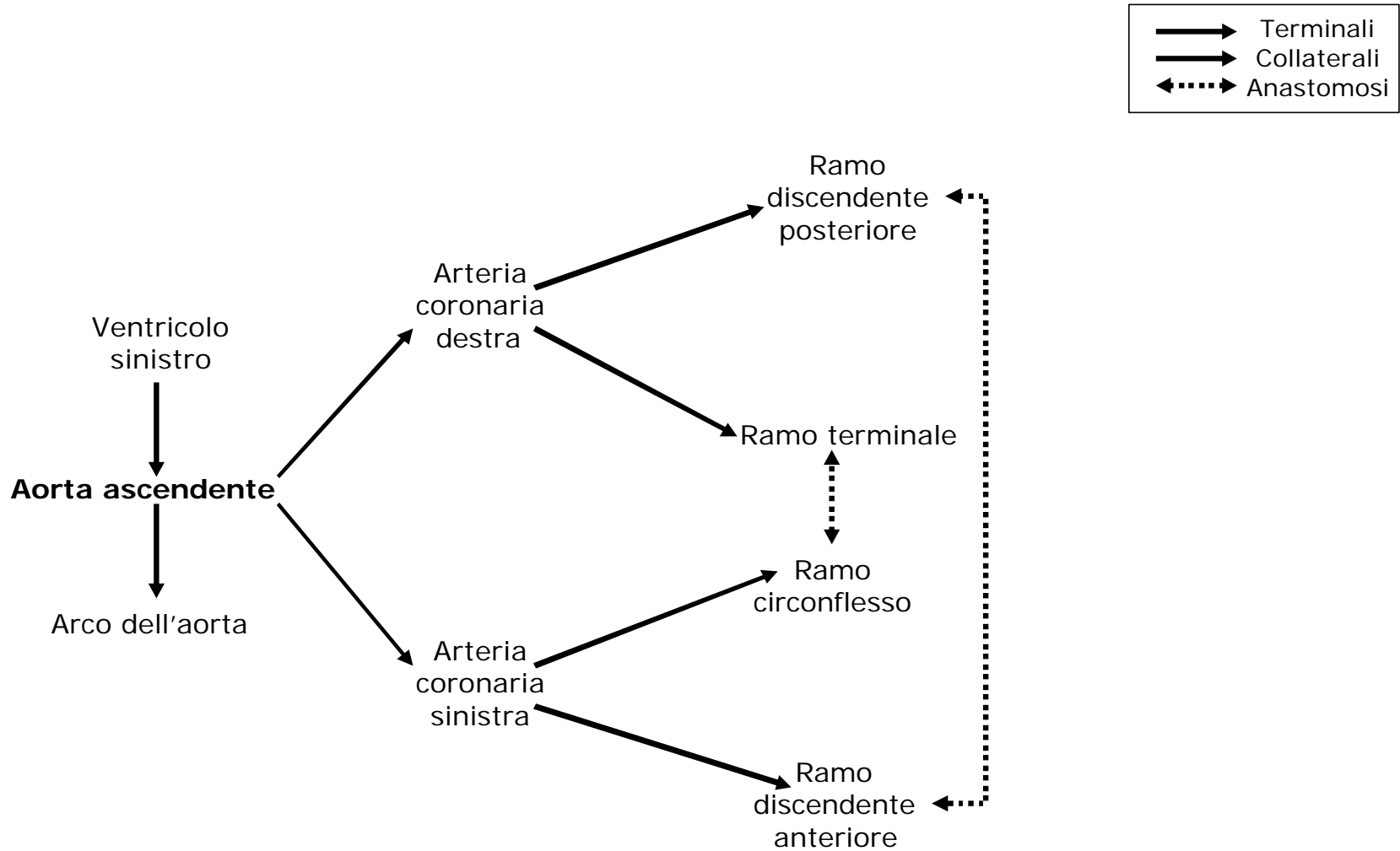

Aorta toracica

→ Terminali
→ Collaterali



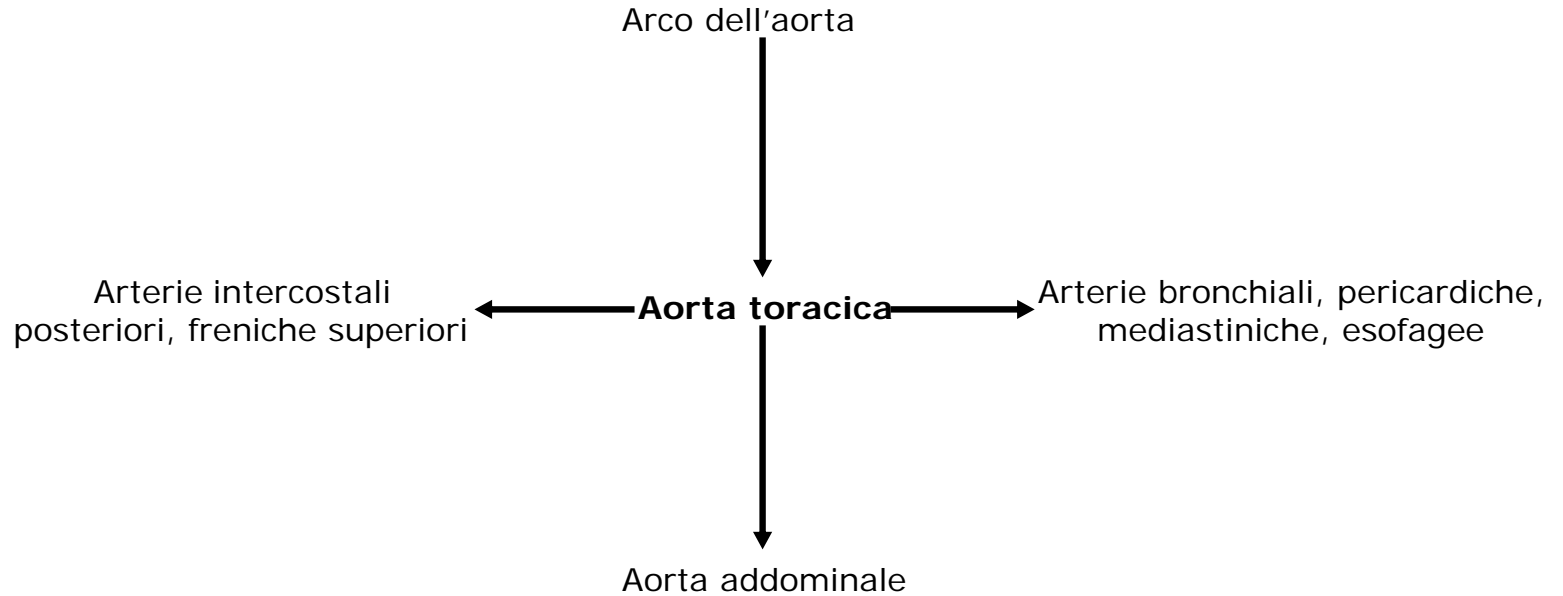

Aorta addominale



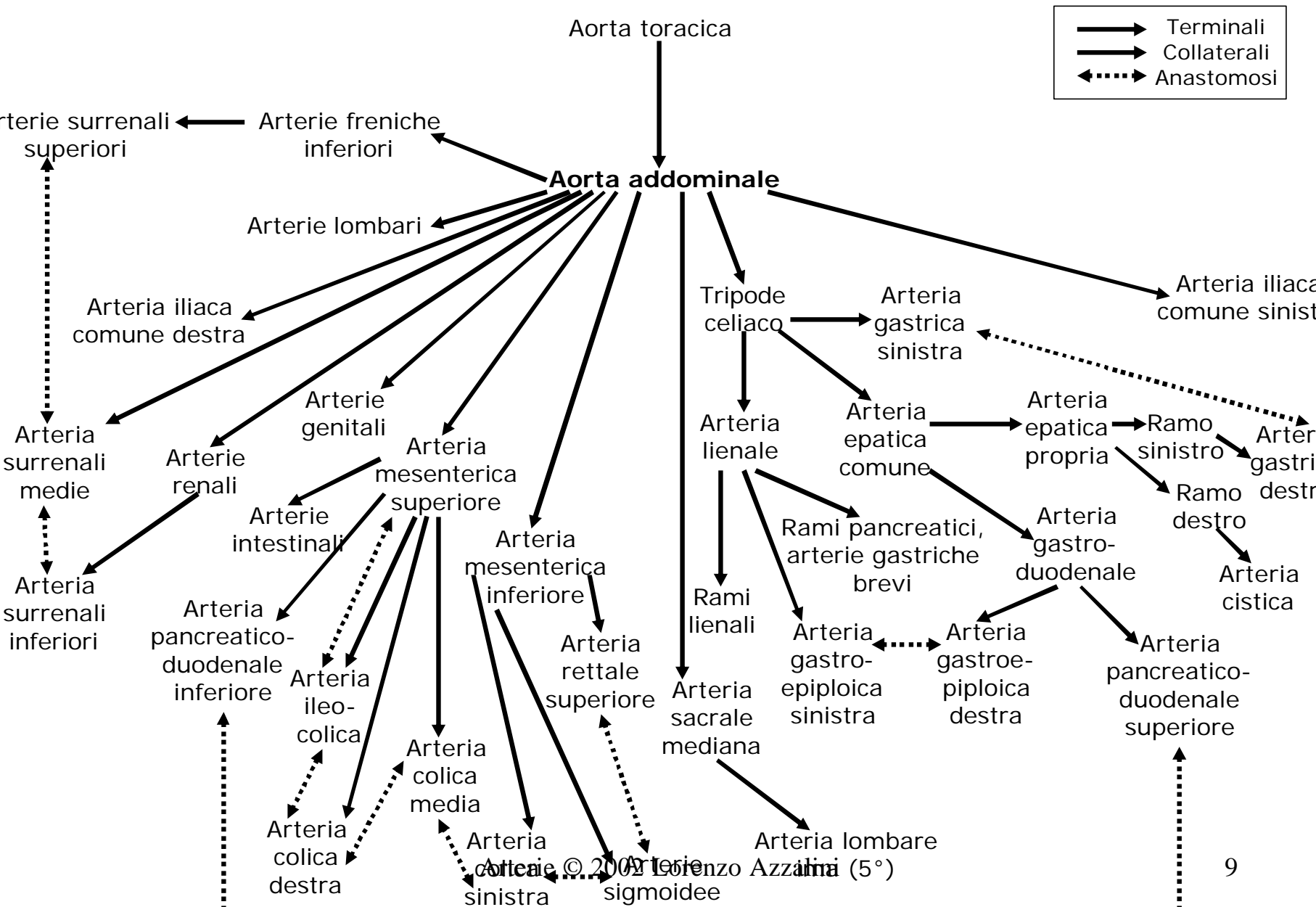

Arteria iliaca comune

